CASE REPORT Open Access

Cyclin D1 + large B-cell lymphoma with altered CCND1 and BCL-6 rearrangements: a diagnostic challenge



Da Gao¹ and Zach Liu^{2*}

Abstract

Background: A subset of diffuse large B-cell lymphoma may show aberrant cyclin D1 expression, which may be confused with blastoid mantle cell lymphoma. These cases usually lack of CCND1 gene rearrangement. Duplication of CCND1 gene was attributed to some of the cases with cyclin D1 expression. The mechanism of overexpression of CCND1 in other cases was not well documented.

Case presentation: We report a case of diffuse large B-cell lymphoma with cyclin D1 expression. The underlying mechanism for cyclin D1 expression was due to an abnormal gene rearrangement involving BCL-6 and CCND1, which was different from most reported cases. Rare cases with similar genetic profile were reported and were classified as diffuse large B-cell lymphoma.

Conclusion: The phenotype and genetic abnormalities of DLBCL with cyclin D1 overexpression can be complex and may be difficult to differentiate from blastoid and pleomorphic variants of mantle cell lymphoma.

Keywords: DLBCL, Cyclin D1, CCND1, BCL-6, MCL

Background

Diffuse large B-cell lymphoma, NOS (DLBCL), is a heterogeneous group of lymphomas with many morphologic and immunophenotypic variants and molecular subtypes. It can be subclassified into germinal center B-cell origin (GCB) and activated B-cells origin (ABC) based on its gene expression profile [1]. The GCB and ABC subtypes of DLBCL can be predicted using a panel of only 3 immunohistochemical stains (CD10, bcl-6, and MUM1). Compared with the cDNA microarray, this immunostaining panel reproduced the gene expression results in 71% of GCB and 88% of non-GCB cases and predicted for survival in a similar manner [2, 3]. BCL-6 gene rearrangement is the most frequent gene rearrangement in DLBCL and was reported in 30-35% of cases. Double-hit lymphoma is a subgroup of DLBCL with MYC rearrangement combined with BCL-2 and/or BCL-6 gene rearrangement, which has an aggressive course and

t(11;14)(13;q23) translocation between IgH and CCND1 is the hallmark of mantle cell lymphoma (MCL). cyclin D1 expression due to t (11;14, 13;q23) translocation between IgH and CCND1 is present in > 95% of cases including the minority of CD5 negative MCL. Variant CCND1 translocations do exist. In cases of cyclin D1 negative and lack of t (11;14)(q13;q23) MCL, cyclin D2 or cyclin D3 is highly expressed [6]. SOX11 staining is very valuable marker for diagnosis of MCL. Sox11 is positive in > 90% of MCL, including cyclin D1-negative and blastoid cases. Aberrant phenotypes have been described including absence of CD5, expression of CD10 or BCL-6 [7, 8], which may also be a pitfall for diagnosis.

Typically, the DLBCL can be distinguished from the blastoid or pleomorphic variant of MCL by the absence of CCND1/IgH translocation and lack of cyclin D1 and SOX11expression [9–11]. However, rare DLBCLs may show cyclin D1 expression in absence of t (11,14)(q13;q23) or SOX11 expression. These cases can raise a diagnostic challenge and

²Department of Pathology Rutgers University, New Brunswick, NJ, USA Full list of author information is available at the end of the article



poor prognosis [4]. More biomarkers are being evaluated for lymphoma diagnosis [5].

^{*} Correspondence: zliu1999@yahoo.com

Gao and Liu Biomarker Research (2019) 7:11 Page 2 of 7

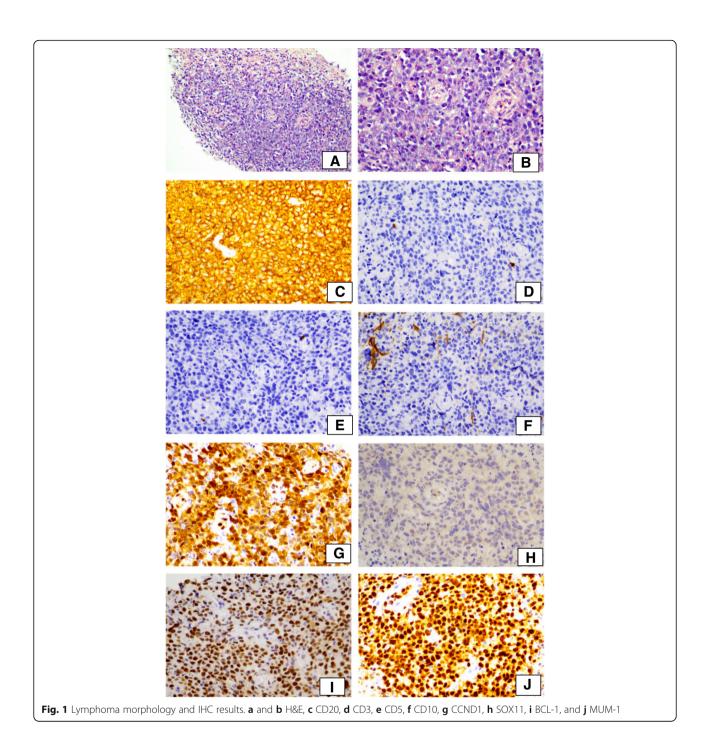

misdiagnosed as MCL. Duplication of CCND1 gene was attributed to some of the cases with CCND1 expression. The mechanism of overexpression of CCND1 in other cases was not well documented. Herein, we report a case of DLBCL with cyclin D1 expression and unusual genetic rearrangement involving CCND1 and BCL-6. We also focus on the value of SOX11 in the differential diagnosis of mantle cell lymphoma and CCND1+ DLBCL.

Case presentation

This was a 76-year-old man who was admitted to the hospital due to abnormal liver function tests and septic shock associated with systemic bacterial infection. Further workup during hospital stay revealed multifocal lymphadenopathy including cervical and inguinal regions. Ultrasound guided biopsy was performed from an inguinal lymph node. The patient was discharged after treatment of infection, improving cardiovascular

Gao and Liu Biomarker Research (2019) 7:11 Page 3 of 7

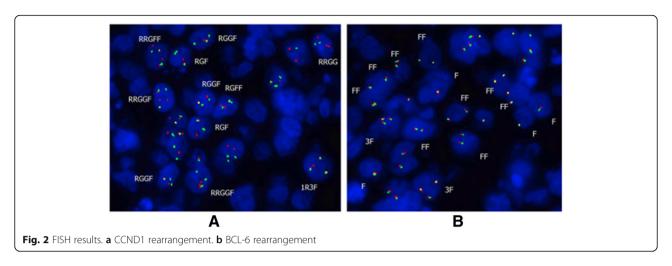

symptoms and liver function. The patient electively refused treatment for lymphoma.

Histology and immunohistochemistry

The biopsy showed diffuse large lymphoid cell infiltration with necrosis without recognizable follicular architecture. The lymphocytes showed moderate amount of cytoplasm and round nuclei with prominent nucleoli.

Immunohistochemical stains (IHC) with the following antibodies were performed following standard IHC protocol on Leica Bond Max stainer. The following antibodies from DAKO were used for staining: CD20, PAX5, CD3, CD5, CD10, CD23, CCND1, BCl-2, BCL-6, MUM1, SOX11 and Ki67.

IHC stains showed that the tumor cells were positive for CD20, cyclin D1, BCL6 and MUM-1. There was no CD5 or CD10 expression. SOX11 was negative (Fig. 1). EBER was negative. Proliferation index by ki67 was 80%.

FISH

Interphase fluorescence in situ hybridization (FISH) was performed in the cytogenetic laboratory at Department of Pathology, Duke University Health System. Briefly, 4um sections were cut and de-paraffinized, FISH for CCDN1/IgH was performed using dual color, dual fusion probe from Abbott Molecular. This probe targets the CCND1 locus at 11q13 and the IgH locus at 14q23 for detection of the fusion gen associated with the translocation of 11;14. FISH for BCL-2, BCL-6 and myc were also performed using the probes from Abbott molecular.

Abnormal hybridization patterns with at least 2 fusion signals were overserved in 23/100 (23%) of the nuclei examined. The predominant abnormal signal pattern, presented in 13 cells, was consistent with two CCND1, one IgH and two fusion signals. Additional abnormal signal patterns with a single fusion signal were also observed. Gain and loss of signals, likely related to the

truncation of nuclei in paraffin sections, was also observed.

39–52% of interphase nuclei examined showed an atypical pattern for the BCL6 locus consistent with either atypical rearrangement or partial deletion of the locus, and 3 signals for the IGH locus, consistent with CCND1/IGH fusion. No evidence of MYC (8q24.2) rearrangement or IGH/BCL2 fusion was observed. Taken together all the results from histology and molecular studies, this case was diagnosed to be diffuse large cell lymphoma (DLBCL) with BCL-1 expression (Fig. 2).

Discussion and literature review

We described a case of DLBCL with BCL-1 expression. The phenotype of lymphoma cells was CD5-, CD10-, cyclin D1+, SOX11-, BCL2-, BCL6+ and MUM1+. In contrast to most of reported cases without rearrangement of t (11;14), our case showed gene rearrangement partially involved t (11;14). The predominant abnormal signal pattern for t (11;14) by FISH, presented in 13 cells, was consistent with two CCND1, one IgH and two fusion signals. 39-52% of interphase nuclei examined showed an atypical pattern for the BCL6 locus consistent with either atypical rearrangement or partial deletion of the locus. Evidence of MYC (8q24.2) rearrangement or IGH/BCL2 fusion was observed. The diagnosis was made based on typical DLBCL morphology, lack of SOX11 expression, concurrent BCL-6 rearrangement, lack of typical genetic changes of CCND1/IgH translocation. We believe that this case is best classified as DLBCL, rather than a blastoid variant MCL or a double hit MCL.

Two similar cases have been reported [6]. While the first biopsy specimen of case 1 was positive for BCL6 rearrangement and negative for CCND1 rearrangement on the initial biopsy, the subsequent biopsy specimen was positive for both IGH-CCND1 and BCL-6 gene

Gao and Liu Biomarker Research (2019) 7:11 Page 4 of 7

rearrangements. The lymphoma cells were clonally related based on IgH rearrangement study. Several reciprocal translocations were identified on the second case, including t (3;22), t (4; 12), t (8;13), and t (11;14) translocations. Interphase FISH performed on the paraffin sections identified BCL6 gene rearrangement in 57.5% of cells analyzed and CCND1 rearrangement in 41% (5.5% double fusions and 35.5% single fusion) of cells. The presence of BCL-6 rearrangement, despite of concurrent CCND1 rearrangement, supported the diagnosis of DLBCL as authors stated. Phenotypically both cases were positive for MUM-1 and BCL-6, negative for CD5 or CD10. BCL-1 was positive and SOX11 was negative for both cases. The authors concluded these cases were DLBCL, not blastoid variant MCL. Our case together with these two cases are unique in a way that they both harbor BCL6 rearrangement in addition to altered IGH-CCND1, providing additional evidence for the existence of cyclin D1-positive DLBCL with abnormal IGH-CCND1 [7].

CCND1 gene rearrangements were also reported in another case report by Juskevicius et al. [12], in which one of the two cases showed t (11,14) and BCL6 arrangement, and the gene copy number changes detected by CGH more resembling those from DLBCL rather than MCL; the second case showed complex translocations. The break-apart probe for CCND1 showed split signals in the tumor cells, but the CCND1/IGH probe failed to detect gene fusions. Chromosome analysis using spectral karyotyping on the cells from the bone marrow biopsy of case 2 revealed a complex translocation t (4;11;14)(q22;q13; q32), and metaphase-FISH showed that a major fragment of chromosome 14 bearing the IgH locus was translocated to the long arm of chromosome 4, masking the translocation for conventional interphase-FISH. Both cases were negative for SOX11. More importantly, from the clinical perspective, the course of the first patient did not favor a diagnosis of MCL. This elderly patient achieved complete remission after R-CHOP treatment and was still alive without evidence of recurrence 6 years after diagnosis. The disease course of the second patient was somewhat different in that he was diagnosed with a more widespread lymphoma involving the bone marrow, but he was in complete remission 1 year and 9 months after highdose chemotherapy with autologous stem cell rescue.

It is debatable how to classify these cases of large cell lymphoma with involvement of CCND1 gene rearrangement like our case and the cases from Al-Kawaaz et al. It is possible that there is a grey zone between the blastoid variant of MCL and DLBCL as speculated by Juskevicius et al. However, based on the overall clinical and genetic findings, DLBCL was favored by both Al-Kawaaz and Juskevicius's studies.

Ouestion was also raised whether this case was a double hit lymphoma. Double hit lymphoma (DHL) is defined as a B-cell lymphoma with a MYC translocation combined with an additional translocation involving other known oncogenes, such as BCL-2 and BCL-6 [13]. DHL has been well studied and has an aggressive clinical course and poor prognosis [4, 14]. The hallmark of cytogenetic event in MCL is the t (11;14)(g13;g32) between the IGH and CCND1 genes [15-17]. The double hit MCL is superimposed by additional myc rearrangement. Approximately 5% of all mantle cell lymphomas (MCLs) in the database were CCND1+/MYC+ DH cases [13]. Activation of MYC may bring the cells in an advantageous metabolic state, allowing cells to progress further. Acquisition of a MYC translocation is associated with a dramatic morphologic change in MCL [13]. A case reported by Kallen et al. illustrated this point very well. In this report, both BM and PB karyotypes had t (11;14) along with several secondary aberrations. The FISH studies on cultured peripheral blood cells showed CCND1-IGH fusion signals t (11;14) in 74.3% and monosomy 13 in 79.7% of nuclei examined. FISH performed on FFPE sections of the bone marrow biopsy showed multiple copies (~3-5) of the MYC gene locus at 8q24 in 73.7% of nuclei examined [18]. Our case showed low number of CCND1/IgH translocation (23%) with unconventional pattern. 39-52% of cells showed BCL-6 with unconventional rearrangement. Therefore, it is unlikely that our case was a MCL with subsequent double hit.

Several large series and case reports have been published regarding cyclinD1/BCL-1+ DLBCL. The prevalence is about 1-2% depend on the study [17, 19, 20], while Ehinger et al. reported 4.3% (10 out of 231) and Velar et al. reported 15% (10 out of 66). Ok et al. went even further and reviewed 1435 cases from the DLBCL Ritoximab-CHOP consortium program, the prevalence was 2.1% [7]. Most of these reported cases were negative for t (11;14) translocation. The overexpression of cyclin D1 was attributed to altered/ increased CCND1 gene copy number in a subset of the cases [7, 17, 21]. The mechanism of overexpression of cyclin D1 in other cases was not well documented. Compared with patients who had cyclin D1-negative DLBCL, men were more commonly affected with cyclin D1-positive DLBCL, and they were significantly younger. There were no other significant differences in clinical presentation, pathologic features, overall survival, or progression-free survival between these two subgroups of patients with DLBCL (6). Recent publication of Cyclin D1-positive mediastinal large B-cell lymphoma with copy number gains of CCND1 gene by Chan further supported the above observation [22].

Gao and Liu Biomarker Research (2019) 7:11 Page 5 of 7

Initial reported cases of DLBCL with cyclin D1 expression were thought as non-GC phenotype. However, the study from Ok et al. showed only 56.7% were non-GC cell origin. The non-GC type was typically positive for MUM-1 and the GC type was typically CD10+ and BCL6+. CD5 positive DLBCL cases were rare. Our case was CD5-, CD10-, MUM-1+, consistent with a no GC type. Regardless, both type of GC or non-GC DLBCL should be negative for SOX11.

Because of cyclin D1 expression, MCL is inevitably a differential diagnosis. MCL is a distinctive lymphoma type characterized by the presence of CCND1 translocation with overexpression of cyclin D1 and positive SOX11. MCL usually presents with advanced stage and rapid clinical progression. The diagnosis is in most instances uncomplicated, but cases with variant morphologies or immunophenotypes may cause diagnostic difficulties.

Unusual variants of MCL have been documented and reviewed by Fratoni in 2017 [23]. Morphologically, the classic variant, composed of the "classical" morphology, is detectable in about 90% of MCL cases, while the remaining approximately 10% are considered MCL variants, which include the small cell variant (chronic lymphocytic leukemia-like), the monocytoid-like variant, the MCL with plasmacytic differentiation, the pleomorphic variant and the blastoid variant. The latter two variants need to be differentiated from DLBCL especially in situation with aberrant phenotype.

Typically, the phenotype of MCL is CD5+, cyclin D1+ and SOX11, and negative for CD10, CD23, BCL-6 and MUM-1. Variations in immunophenotypes do occur. Lack of CD5 expression is well documented, as reported as early as 2002 [8]. Aberrant expression of CD10 and BCL6 in MCL has been reported. In Pizzi's report, BCL6 and /or CD10 expression were documented in 15.8% (26 out of 165) of MCL; in particular BCL6 were detected in 10.3% (17 out of 165), and CD10 in 6.7%). two of 165 samples showed double positivity for CD10 and BCl6. MUM-1 was also detected in some of the cases [21]. While BCL6+/MUM1+ were seen in most (75%) cyclin D1-positive DLBCLs (13), the aberrant expression of BCL6 and MUM1 also appeared on classical, pleomorphic and blastoid variants of MCL.

The SOX11 gene, mapping at chromosome 2p25.3, encodes a transcription factor of 441 amino acids, which belongs to a family of approximately 20 genes characterized by the presence of a conserved DNA-binding highmobility group domain. SOX11 emerged as a very useful marker for the diagnosis of MCL to distinguish from DLBC with cyclin D1 expression [19, 24–27]. Mozos et al. investigated protein expression by immunohistochemistry in a series of 54 cyclin D1-positive MCL,

and 209 other lymphoid neoplasms, virtually all MCL were strongly positive for SOX11 (50/54, 93%), with a nuclear pattern. SOX11 was positive also in the 12 cyclin D1-negative cases of MCL, six cases of lymphoblastic lymphomas, two of eight cases of Burkitt's lymphoma, and two of three Tprolymphocytic leukemias, but was negative in the remaining lymphoid neoplasms. Of note, more than half of the cyclin D1 negative cases (22/40) showed CCND2 translocation [28].

SOX11 plays an import role in the differential diagnosis of MCL. Recent studies on molecular pathogenesis in the development of MCL provided better understanding of CCND1 and SOX 11 expression. MCL can be categorized into two types based on the proposed cell origin. One type is abnormal naive cells, IgVH unmutated/minimally mutated, colonized in the mantle zones, these cells already have additional molecular genetic abnormalities, such as inactivating ATM mutations. This type of MCL frequently involves lymph nodes and extranodal tissue. They may progress to classical MCL which most frequently is SOX11+; ultimately, progression to blastoid or pleomorphic MCL may occur. The second category is MCL with somatic hypermutation, leading to SOX11-MCL that are more genetically stable for long periods of time and which preferentially involve peripheral blood, bone marrow (BM), and sometimes the spleen. These MCL, however, may undergo additional molecular/cytogenetic abnormalities, particularly TP53 abnormalities, leading to clinical and sometimes morphological progression [29].

For diagnosis purpose, SOX11 expression is primarily analyzed by immunohistochemistry (IHC). Molecular quantification of SOX11 in conjunction with immunoglobulin variable heavy chain gene mutation (IgVH) status may contribute to the identification of two forms of MCL (IgVH mutated and unmutated), may also be used for MRD quantification. Magne et al. described an RT-qPCR assay for SOX11 expression to better characterize MCL at diagnosis. By using appropriate housekeeping genes, the authors studied a cohort of B-cell malignancies to define an easy-to-use molecular tool for distinguishing MCL from other B lymphoproliferative disorders [30].

The few reported cases of DLBCL with CCND1 involvement were treated as DLBCL [31]. The outcomes were variable. The coordinate genetic signatures may be useful in providing a roadmap for an actionable DLBCL classification [32–34]. The DLBCL outcome-associated genetic signatures may guide the development of rational single-agent and combination therapies and or targeted therapy in the future, such as those emerging therapies for mantle cell lymphoma [35–38].

Gao and Liu Biomarker Research (2019) 7:11 Page 6 of 7

Conclusion

The phenotype and genetic abnormalities of DLBCL with cyclin D1 overexpression can be complicated and may be difficult to differentiate from the blastoid and pleomorphic variants of MCL. Comprehensive IHC and molecular/genetic studies are essential for an accurate diagnosis. If a DLBCL with aberrant expression of cyclin D1 is detected, complete work-up including IHC for CD5, CD10, BCL6, MUM-1 and SOX11, and FISH for CCND1, BCL-2, BCL6, c-myc should be performed to better characterize the neoplastic process.

Abbreviations

DH: Double hit; DLBCL: Diffuse large B-cell lymphoma.; EBER: Epstein-Barr virus-encoded mRNA; EBV: Epstein-Barr virus; FISH: Fluorescence in-situ hybridization; GCB: Germinal center B-cell; MCL: Mantle cell lymphoma; R-CHOP: Rituximab plus cyclophosphamide, doxorubicin, vincristine and prednisolone: RT; SOX11: Sex-determining region Y-box 11; WHO: World Health Organization

Acknowledgements

Lymphoma FISH study was performed at cytogenetic laboratory, Department of pathology, Duke University.

Authors' contributions

ZL was responsible for the conception of the study, interpretation and the primary writing of the manuscript. DG collected the clinical data and contributed to the execution of the study. Both authors read and approved the final manuscript.

Funding

There is no funding for this report.

Availability of data and materials

The lymphoma diagnostic H&E slides, IHC slides and FISH report from Duke university are available.

Consent for publication

Consent for this case report was taken from the patient.

Competing interests

The authors declare that they have no competing interests.

Author details

¹Department of hematology and oncology, The affiliated hospital of Inner Mongolia Medical University, Hohhot, China. ²Department of Pathology Rutgers University, New Brunswick, NJ, USA.

Received: 14 January 2019 Accepted: 22 May 2019 Published online: 03 June 2019

References

- Swerdlow SH, Campo E, Pileri SA, Harris NL, Stein H, Siebert R, Advani R, Ghielmini M, Salles GA, Zelenetz AD, Jaffe ES. The 2016 revision of the World Health Organization classification of lymphoid neoplasms. Blood. 2016;127(20):2375–90.
- Hans CP, Weisenburger DD, Greiner TC, Gascoyne RD, Delabie J, Ott G, Muller-Hermelink HK, Campo E, Braziel RM, Jaffe ES, Pan Z, Farinha P, Smith LM, Falini B, Banham AH, Rosenwald A, Staudt LM, Connors JM, Armitage JO, Chan WC. Confirmation of the molecular classification of diffuse large Bcell lymphoma by immunohistochemistry using a tissue microarray. Blood. 2004;103(1):275–82.
- Scott DW, Wright GW, Williams PM, Lih CJ, Walsh W, Jaffe ES, Rosenwald A, Campo E, Chan WC, Connors JM, Smeland EB, Mottok A, Braziel RM, Ott G, Delabie J, Tubbs RR, Cook JR, Weisenburger DD, Greiner TC, Glinsmann-Gibson BJ, Fu K, Staudt LM, Gascoyne RD, Rimsza LM. Determining cell-oforigin subtypes of diffuse large B-cell lymphoma using gene expression in formalin-fixed paraffin-embedded tissue. Blood. 2014;123(8):1214–7.

- Li S, Desai P, Lin P, Yin CC, Tang G, Wang XJ, Konoplev SN, Khoury JD, Bueso-Ramos CE, Medeiros LJ. MYC/BCL6 double-hit lymphoma (DHL): a tumour associated with an aggressive clinical course and poor prognosis. Histopathology. 2016;68(7):1090–8.
- Arribas Arranz J, Winter DN, Drexler HG, Eberth S. Suitability of Yin Yang 1 transcript and protein levels for biomarker studies in B cell non-Hodgkin lymphoma. Biomarker Research. 2018;6(1):11.
- Al-Kawaaz M, Mathew S, Liu Y, Gomez ML, Chaviano F, Knowles DM, Orazi A, Tam W. Cyclin D1-positive diffuse large B-cell lymphoma with IGH-CCND1 translocation and BCL6 rearrangement: a report of two cases. Am J Clin Pathol. 2015;143(2):288–99.
- Ok CY, Xu-Monette ZY, Tzankov A, O'Malley DP, Montes-Moreno S, Visco C, Moller MB, Dybkaer K, Orazi A, Zu Y, Bhagat G, Richards KL, Hsi ED, Han van Krieken J, Ponzoni M, Farnen JP, Piris MA, Winter JN, Medeiros LJ, Young KH. Prevalence and clinical implications of cyclin D1 expression in diffuse large B-cell lymphoma (DLBCL) treated with immunochemotherapy: a report from the international DLBCL rituximab-CHOP consortium program. Cancer. 2014;120(12):1818–29.
- Zare SY, Wang HY. CD5(–)/SOX-11(–) mantle cell lymphoma with concomitant monotypic plasmacytic differentiation. Blood. 2016;128(14):1904.
- Heine S, Kleih M, Giménez N, Böpple K, Ott G, Colomer D, Aulitzky WE, van der Kuip H, Silkenstedt E. Cyclin D1-CDK4 activity drives sensitivity to bortezomib in mantle cell lymphoma by blocking autophagy-mediated proteolysis of NOXA. J Hematol Oncol. 2018;11(1):112.
- 10. Masamha CP. The drive to generate multiple forms of oncogenic cyclin D1 transcripts in mantle cell lymphoma. Biomarker Res. 2017;5(1):16.
- Steiner RE, Romaguera J, Wang M. Current trials for frontline therapy of mantle cell lymphoma. J Hematol Oncol. 2018;11(1):13.
- Juskevicius D, Ruiz C, Dirnhofer S, Tzankov A. Clinical, morphologic, phenotypic, and genetic evidence of cyclin D1-positive diffuse large B-cell lymphomas with CYCLIN D1 gene rearrangements. Am J Surg Pathol. 2014;38(5):719–27.
- Aukema SM, Siebert R, Schuuring E, van Imhoff GW, Kluin-Nelemans HC, Boerma EJ, Kluin PM. Double-hit B-cell lymphomas. Blood. 2011;117(8):2319–31.
- Swerdlow SHCE, Harris NL, Jaffe ES, Pileri SA, TJ SH. WHO classification of Tumours of Haematopoietic and lymphoid tissues. Lyon: IARC. 2017:291.
- 15. Navarro A, Clot G, Royo C, Jares P, Hadzidimitriou A, Agathangelidis A, Bikos V, Darzentas N, Papadaki T, Salaverria I, Pinyol M, Puig X, Palomero J, Vegliante MC, Amador V, Martinez-Trillos A, Stefancikova L, Wiestner A, Wilson W, Pott C, Calasanz MJ, Trim N, Erber W, Sander B, Ott G, Rosenwald A, Colomer D, Gine E, Siebert R, Lopez-Guillermo A, et al. Molecular subsets of mantle cell lymphoma defined by the IGHV mutational status and SOX11 expression have distinct biologic and clinical features. Cancer Res. 2012;72(20):5307–16.
- Royo C, Navarro A, Clot G, Salaverria I, Gine E, Jares P, Colomer D, Wiestner A, Wilson WH, Vegliante MC, Fernandez V, Hartmann EM, Trim N, Erber WN, Swerdlow SH, Klapper W, Dyer MJ, Vargas-Pabon M, Ott G, Rosenwald A, Siebert R, Lopez-Guillermo A, Campo E, Bea S. Non-nodal type of mantle cell lymphoma is a specific biological and clinical subgroup of the disease. Leukemia. 2012;26(8):1895–8.
- Vela-Chavez T, Adam P, Kremer M, Bink K, Bacon CM, Menon G, Ferry JA, Fend F, Jaffe ES, Quintanilla-Martinez L. Cyclin D1 positive diffuse large B-cell lymphoma is a post-germinal center-type lymphoma without alterations in the CCND1 gene locus. Leuk Lymphoma. 2011;52(3):458–66.
- Kallen ME, Kim Y, Yang L, Rao NP, Tirado CA. A cryptic t (11;14) translocation in mantle cell lymphoma highlights the importance of FISH. J Assoc Genet Technol. 2015;41(1):13–6.
- Hsiao SC, Cortada IR, Colomo L, Ye H, Liu H, Kuo SY, Lin SH, Chang ST, Kuo TU, Campo E, Chuang SS. SOX11 is useful in differentiating cyclin D1-positive diffuse large B-cell lymphoma from mantle cell lymphoma. Histopathology. 2012;61(4):685–93.
- Rodriguez-Justo M, Huang Y, Ye H, Liu H, Chuang SS, Munson P, Prada-Puentes C, Kim I, Du MQ, Bacon CM. Cyclin D1-positive diffuse large B-cell lymphoma. Histopathology. 2008;52(7):900–3.
- Ehinger M, Linderoth J, Christensson B, Sander B, Cavallin-Stahl E. A subset of CD5- diffuse large B-cell lymphomas expresses nuclear cyclin D1 with aberrations at the CCND1 locus. Am J Clin Pathol. 2008;129(4):630–8.

Gao and Liu Biomarker Research (2019) 7:11 Page 7 of 7

- Chen BJ, Ruminy P, Roth CG, Bisig B, Mankel B, Steinhilber J, Bohers E, Jardin F, Fend F, Swerdlow SH, Copie-Bergman C, de Leval L, Quintanilla-Martinez L. Cyclin D1-positive mediastinal large B-cell lymphoma with copy number gains of CCND1 gene: a study of 3 cases with nonmediastinal disease.
 Am J Surg Pathol. 2019;43(1):110–20.
- Fratoni S. Unusual variants of mantle cell lymphoma. Hematopathology. 2017;2(1):31–49.
- 24. Chen YH, Gao J, Fan G, Peterson LC. Nuclear expression of sox11 is highly associated with mantle cell lymphoma but is independent of t (11;14)(q13;q32) in non-mantle cell B-cell neoplasms. Mod Pathol. 2010;23(1):105–12.
- Mozos A, Royo C, Hartmann E, De Jong D, Baro C, Valera A, Fu K, Weisenburger DD, Delabie J, Chuang SS, Jaffe ES, Ruiz-Marcellan C, Dave S, Rimsza L, Braziel R, Gascoyne RD, Sole F, Lopez-Guillermo A, Colomer D, Staudt LM, Rosenwald A, Ott G, Jares P, Campo E. SOX11 expression is highly specific for mantle cell lymphoma and identifies the cyclin D1negative subtype. Haematologica. 2009;94(11):1555–62.
- Narurkar R, Alkayem M, Liu D. SOX11 is a biomarker for cyclin D1-negative mantle cell lymphoma. Biomark Res. 2016;4:6.
- Soldini D, Valera A, Sole C, Palomero J, Amador V, Martin-Subero JI, Ribera-Cortada I, Royo C, Salaverria I, Bea S, Gonzalvo E, Johannesson H, Herrera M, Colomo L, Martinez A, Campo E. Assessment of SOX11 expression in routine lymphoma tissue sections: characterization of new monoclonal antibodies for diagnosis of mantle cell lymphoma. Am J Surg Pathol. 2014;38(1):86–93.
- Salaverria I, Royo C, Carvajal-Cuenca A, Clot G, Navarro A, Valera A, Song JY, Woroniecka R, Rymkiewicz G, Klapper W, Hartmann EM, Sujobert P, Wlodarska I, Ferry JA, Gaulard P, Ott G, Rosenwald A, Lopez-Guillermo A, Quintanilla-Martinez L, Harris NL, Jaffe ES, Siebert R, Campo E, Bea S. CCND2 rearrangements are the most frequent genetic events in cyclin D1(–) mantle cell lymphoma. Blood. 2013;121(8):1394–402.
- 29. Jares P, Colomer D, Campo E. Molecular pathogenesis of mantle cell lymphoma. J Clin Invest. 2012;122(10):3416–23.
- Magne J, Jenvrin A, Chauchet A, Casasnovas O, Donzel A, Jego L, Aral B, Guy J, Nadal N, Vernerey D, Callier P, Garnache-Ottou F, Ferrand C. Potential added value of a RT-qPCR method of SOX 11 expression, in the context of a multidisciplinary diagnostic assessment of B cell malignancies. Exp Hematoly Oncol. 2018;7(1):5.
- Coiffier B, Thieblemont C, Van Den Neste E, Lepeu G, Plantier I, Castaigne S, Lefort S, Marit G, Macro M, Sebban C, Belhadj K, Bordessoule D, Ferme C, Tilly H. Long-term outcome of patients in the LNH-98.5 trial, the first randomized study comparing rituximab-CHOP to standard CHOP chemotherapy in DLBCL patients: a study by the Groupe d'Etudes des Lymphomes de l'Adulte. Blood. 2010;116(12):2040–5.
- Bodker JS, Severinsen MT, El-Galaly TC, Brondum RF, Laursen MB, Falgreen S, Nyegaard M, Schmitz A, Jakobsen LH, Schonherz AA, Due H, Reinholdt L, Bogsted M, Dybkaer K, Johnsen HE. Molecular classification of tissue from a transformed non-Hogkin's lymphoma case with unexpected long-time remission. Exp Hematol Oncol. 2017;6:3.
- 33. Chapuy B, Stewart C, Dunford AJ, Kim J, Kamburov A, Redd RA, Lawrence MS, Roemer MGM, Li AJ, Ziepert M, Staiger AM, Wala JA, Ducar MD, Leshchiner I, Rheinbay E, Taylor-Weiner A, Coughlin CA, Hess JM, Pedamallu CS, Livitz D, Rosebrock D, Rosenberg M, Tracy AA, Horn H, van Hummelen P, Feldman AL, Link BK, Novak AJ, Cerhan JR, Habermann TM, et al. Molecular subtypes of diffuse large B cell lymphoma are associated with distinct pathogenic mechanisms and outcomes. Nat Med. 2018;24(5):679–90.
- Juskevicius D, Jucker D, Klingbiel D, Mamot C, Dirnhofer S, Tzankov A. Mutations of CREBBP and SOCS1 are independent prognostic factors in diffuse large B cell lymphoma: mutational analysis of the SAKK 38/07 prospective clinical trial cohort. J Hematol Oncol. 2017;10(1):70.
- Albertsson-Lindblad A, Kolstad A, Laurell A, Raty R, Gronbaek K, Sundberg J, Pedersen LB, Ralfkiaer E, Karjalainen-Lindsberg ML, Sundstrom C, Ehinger M, Geisler C, Jerkeman M. Lenalidomide-bendamustine-rituximab in patients older than 65 years with untreated mantle cell lymphoma. Blood. 2016;128(14):1814–20.
- Czuczman NM, Barth MJ, Gu J, Neppalli V, Mavis C, Frys SE, Hu Q, Liu S, Klener P, Vockova P, Czuczman MS, Hernandez-Ilizaliturri FJ. Pevonedistat, a NEDD8-activating enzyme inhibitor, is active in mantle cell lymphoma and enhances rituximab activity in vivo. Blood. 2016;127(9):1128–37.
- 37. Martin P, Maddocks K, Leonard JP, Ruan J, Goy A, Wagner-Johnston N, Rule S, Advani R, Iberri D, Phillips T, Spurgeon S, Kozin E, Noto K, Chen Z, Jurczak

- W, Auer R, Chmielowska E, Stilgenbauer S, Bloehdorn J, Portell C, Williams ME, Dreyling M, Barr PM, Chen-Kiang S, DiLiberto M, Furman RR, Blum KA. Postibrutinib outcomes in patients with mantle cell lymphoma. Blood. 2016:127(12):1559–63.
- Saba NS, Liu D, Herman SE, Underbayev C, Tian X, Behrend D, Weniger MA, Skarzynski M, Gyamfi J, Fontan L, Melnick A, Grant C, Roschewski M, Navarro A, Bea S, Pittaluga S, Dunleavy K, Wilson WH, Wiestner A. Pathogenic role of B-cell receptor signaling and canonical NF-kappaB activation in mantle cell lymphoma. Blood. 2016;128(1):82–92.

Publisher's Note

Springer Nature remains neutral with regard to jurisdictional claims in published maps and institutional affiliations.

Ready to submit your research? Choose BMC and benefit from:

- fast, convenient online submission
- thorough peer review by experienced researchers in your field
- rapid publication on acceptance
- support for research data, including large and complex data types
- gold Open Access which fosters wider collaboration and increased citations
- maximum visibility for your research: over 100M website views per year

At BMC, research is always in progress.

Learn more biomedcentral.com/submissions

